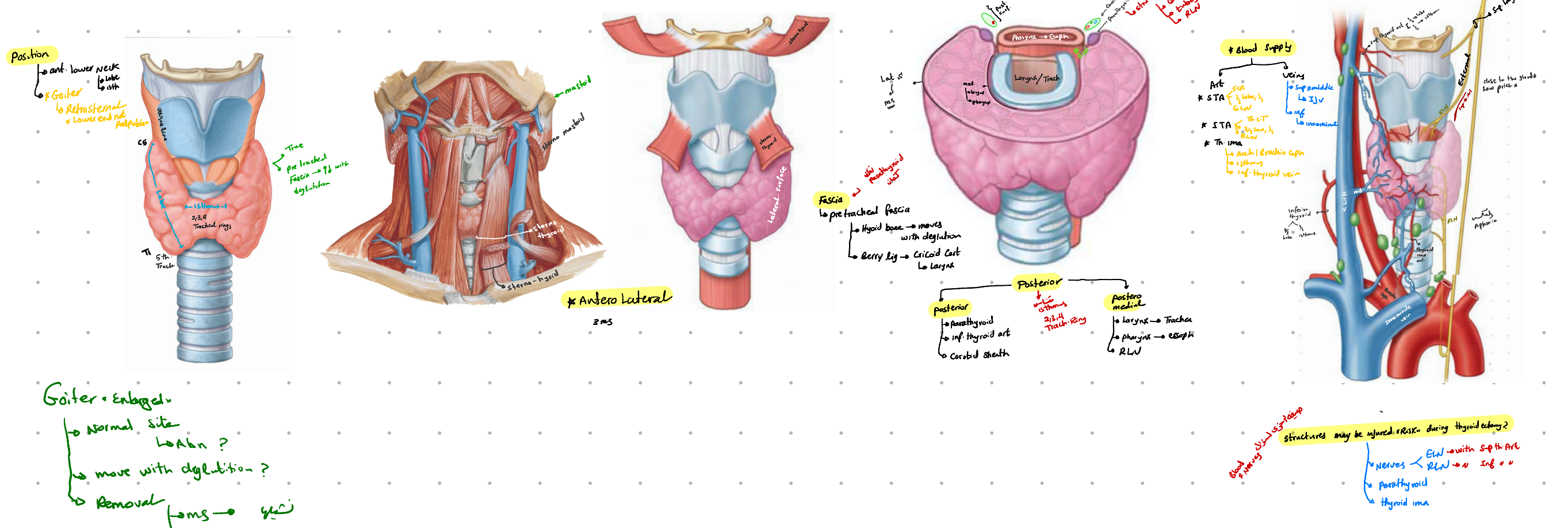

Goiter = Enlarged.
- Normal site
  - Abn ?
- move with deglutition ?
- Removal
  - ms → يشيل
  - structures → Affected
  - مش monotony → ELN
  - " Aphonia / Hoarsness → RLN
  - Blood supply

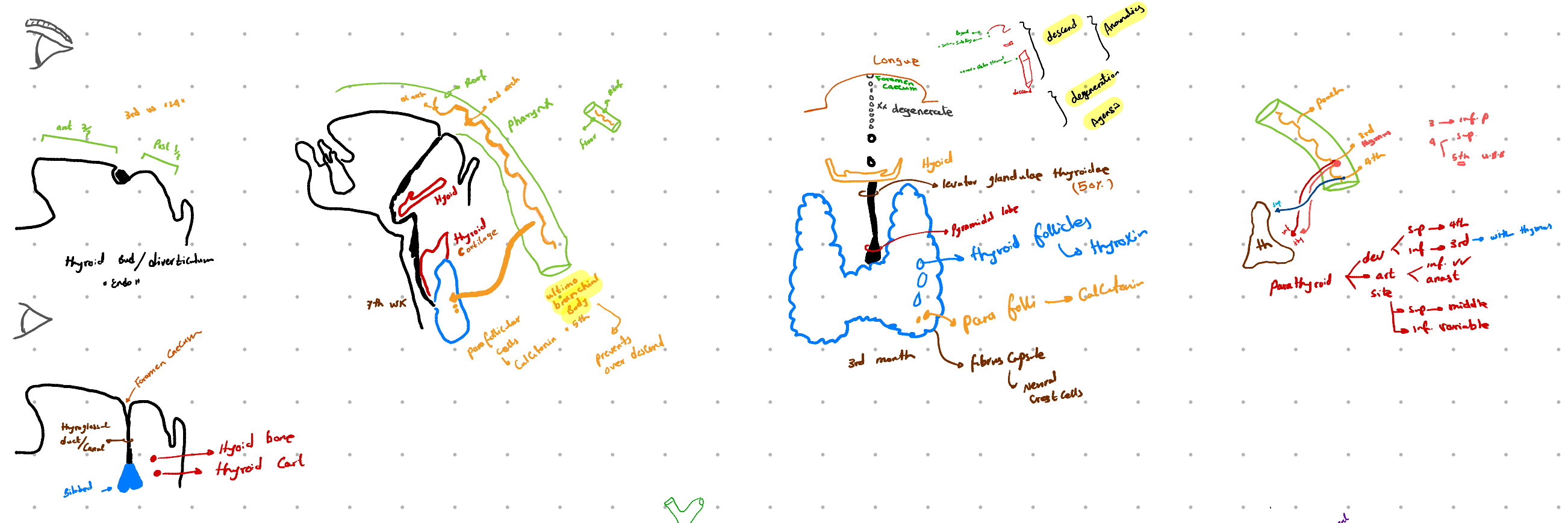

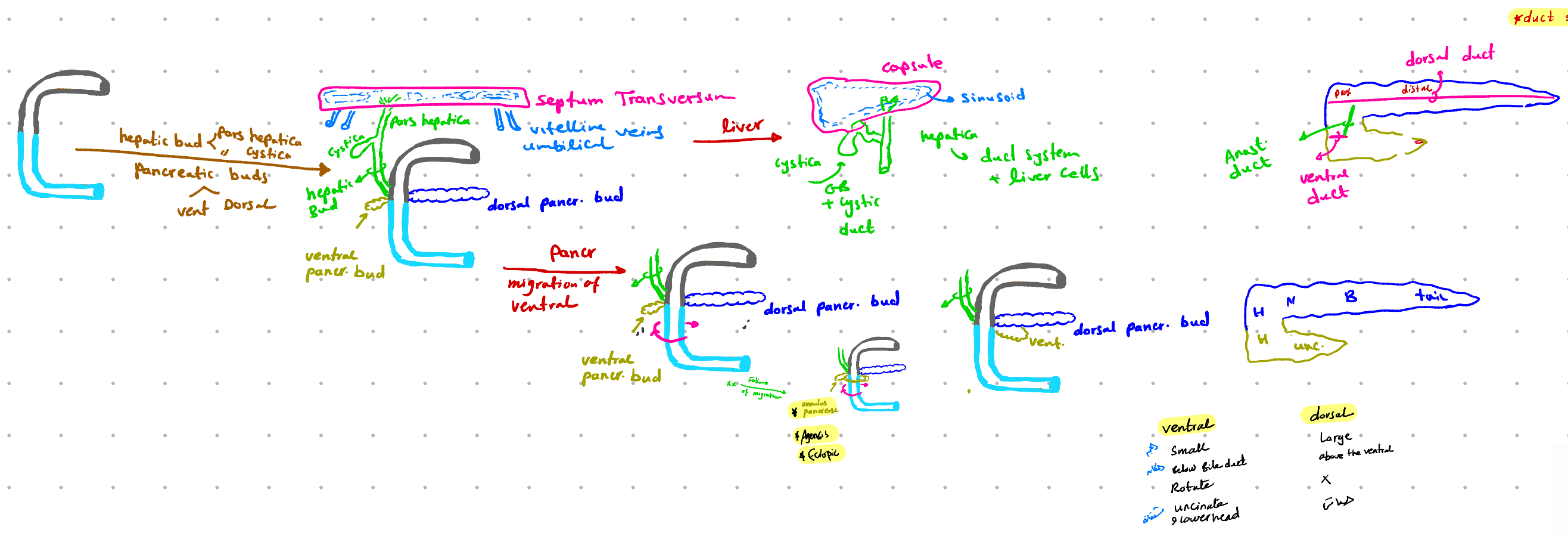

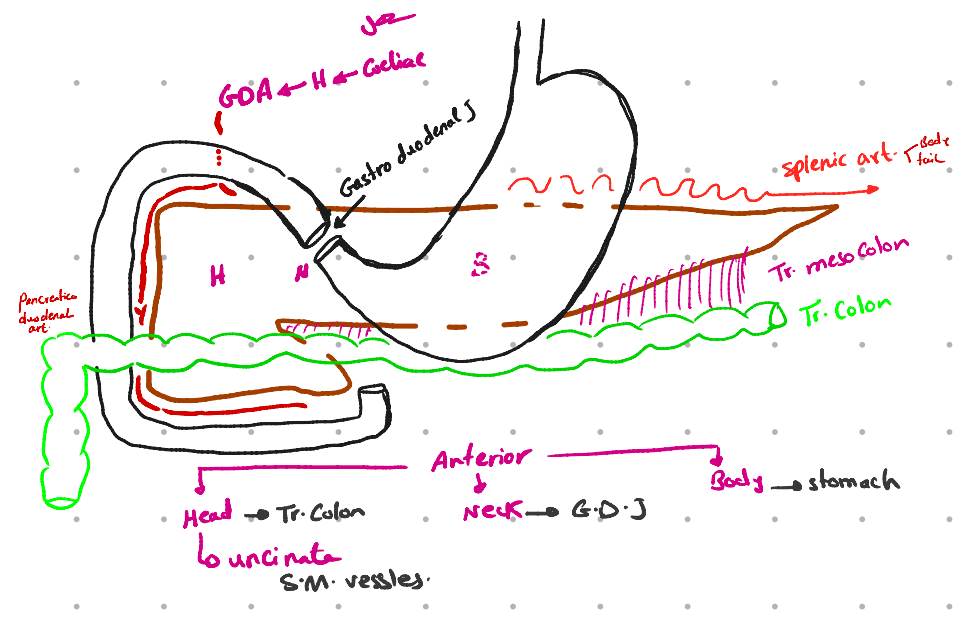

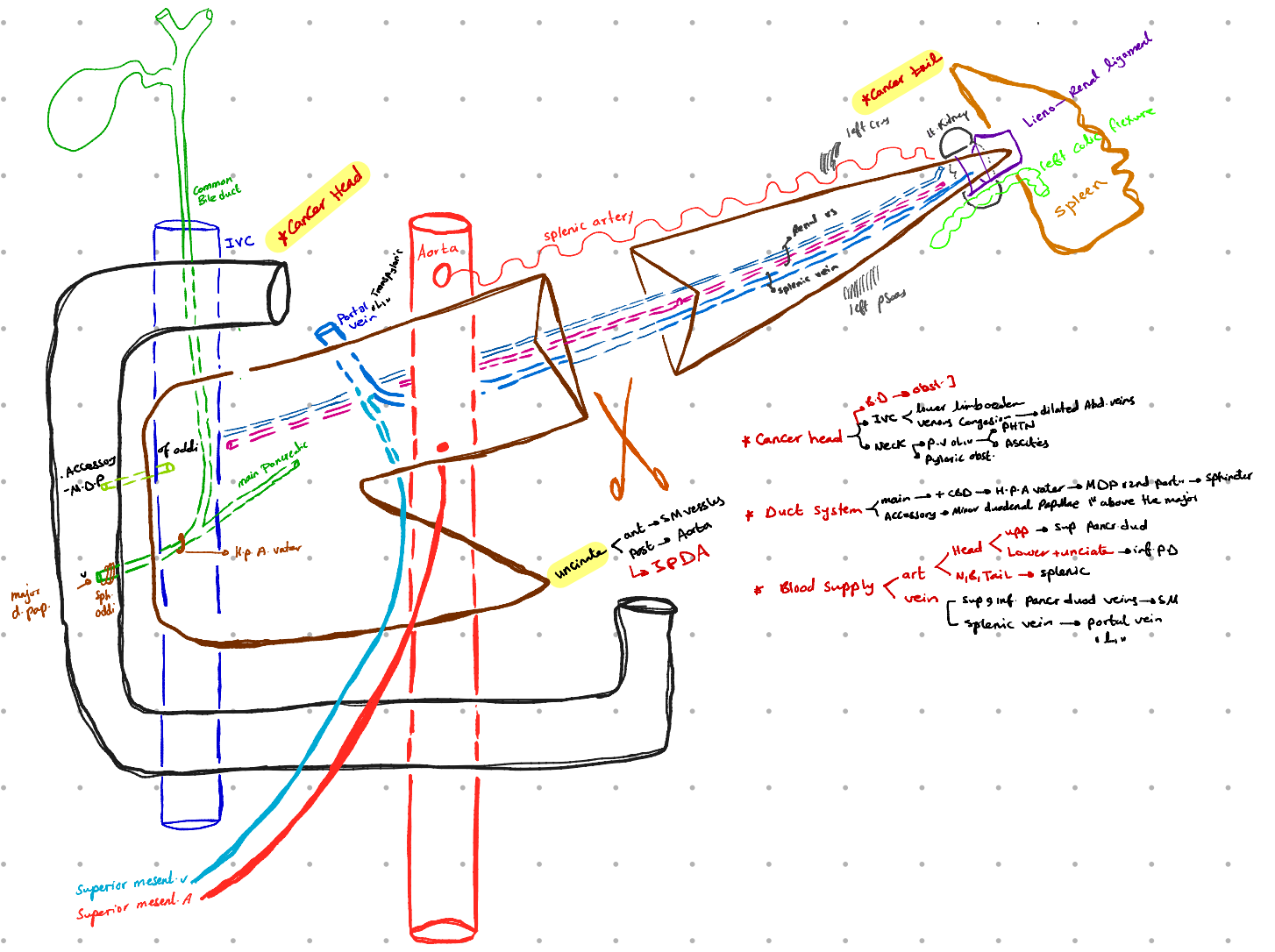

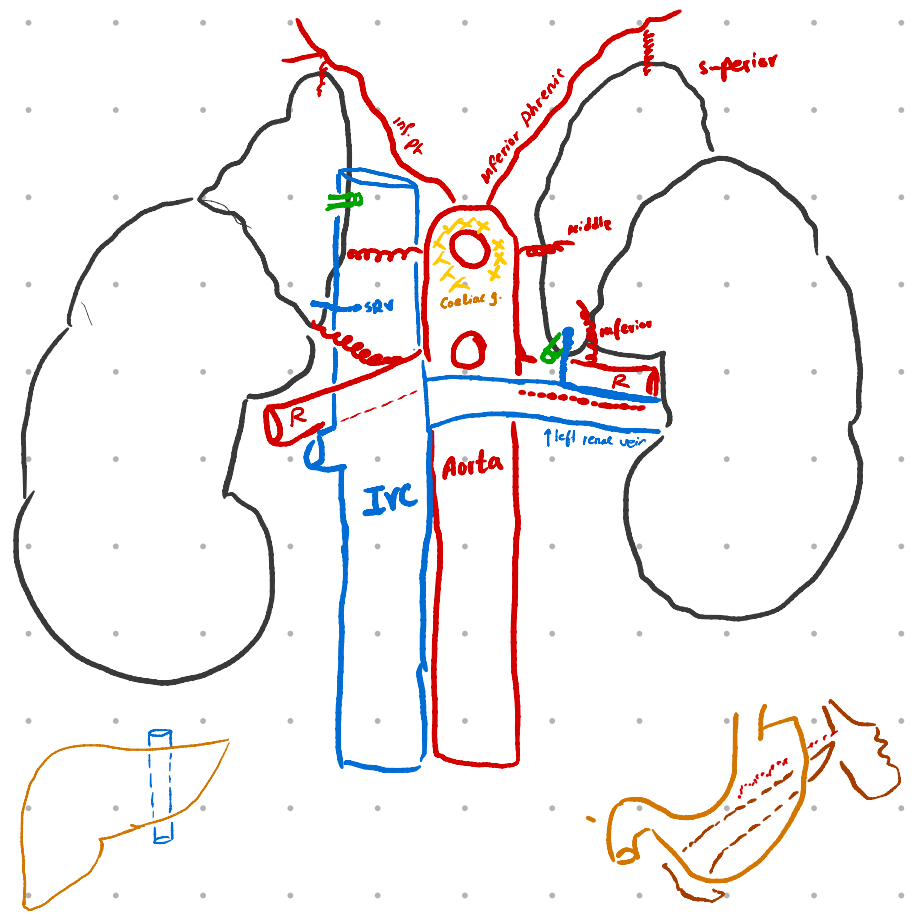

* ant.

* venous

* shape, hilum

* post, medial, artery → The same زي الكبد

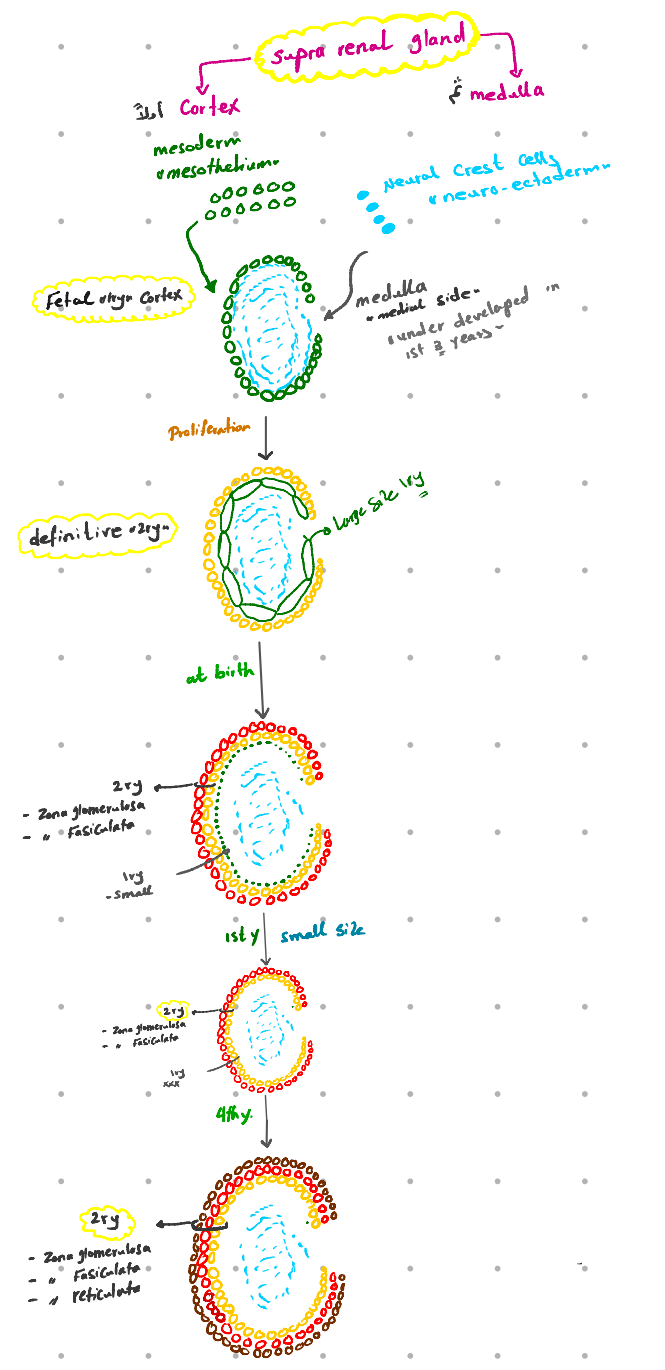

Anomalies
- Ectopic supra renal
- Accessory Cortical tissue
  - * greater omentum
  - * gastro splenic lig
  - * Broad ligament
- " medullary Tissue
  - * Ant. to Abd. Aorta
- Congenital adrenal hyperplasia
  - ↑ Androgen
  - ♀ → masculine - clitoris ↑
  - ♂ → ✓

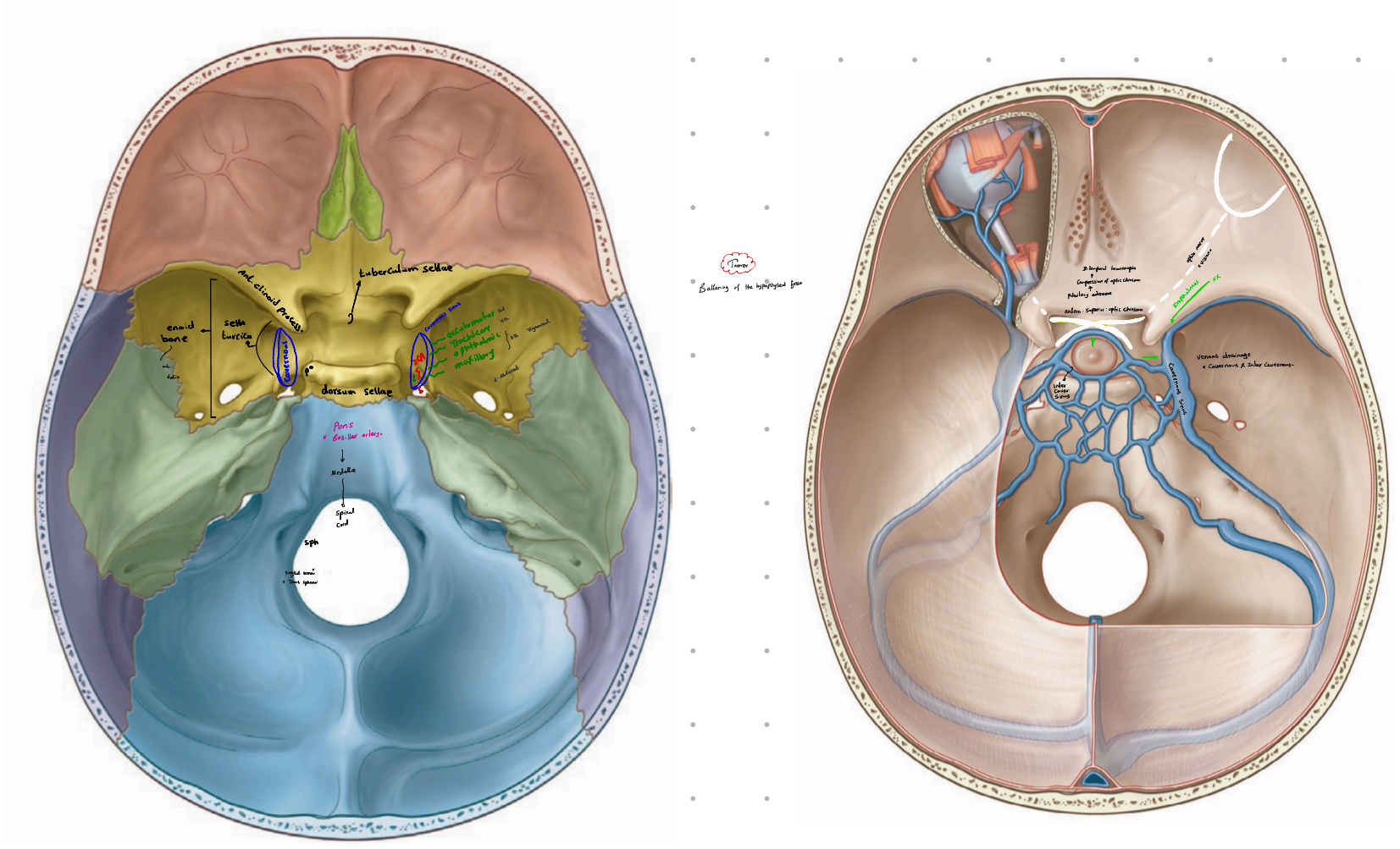

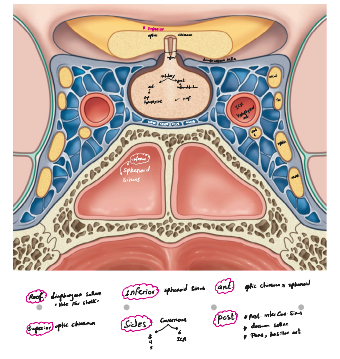

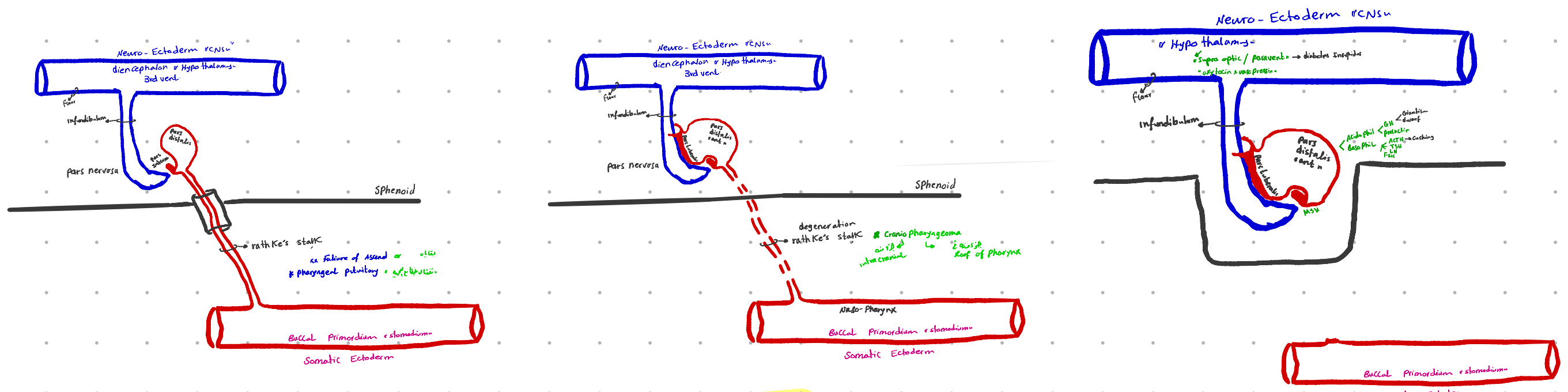

Cranial primordium	Buccal primordium
- ecto	- Roof
- Floor	- upword
- down ward	- Rathk's → degeneration
- Stalk	- ↖ Int / tuber / distalis
- = pars nervosa	- Ant. lobe
- post. lobe	